

Fig. 1A

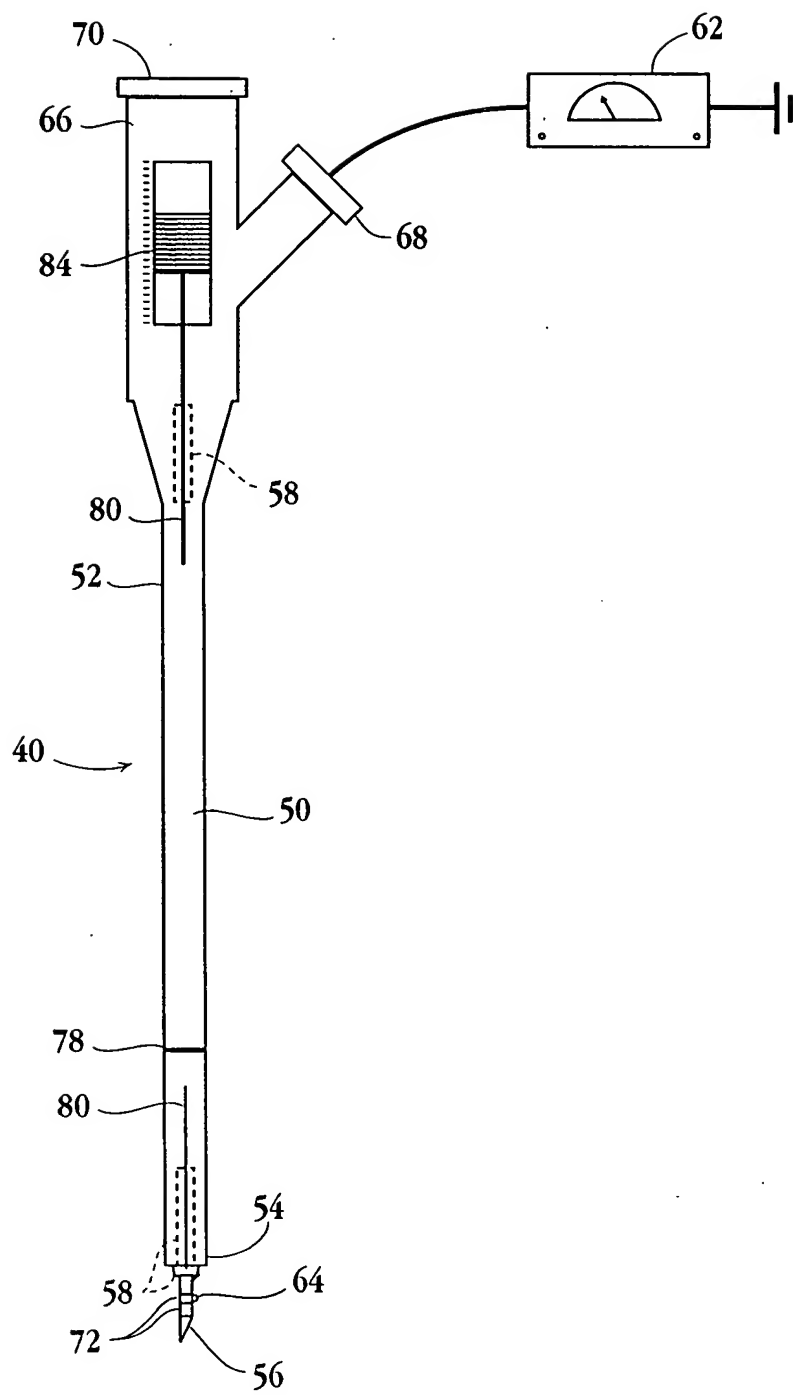

Fig. 1B

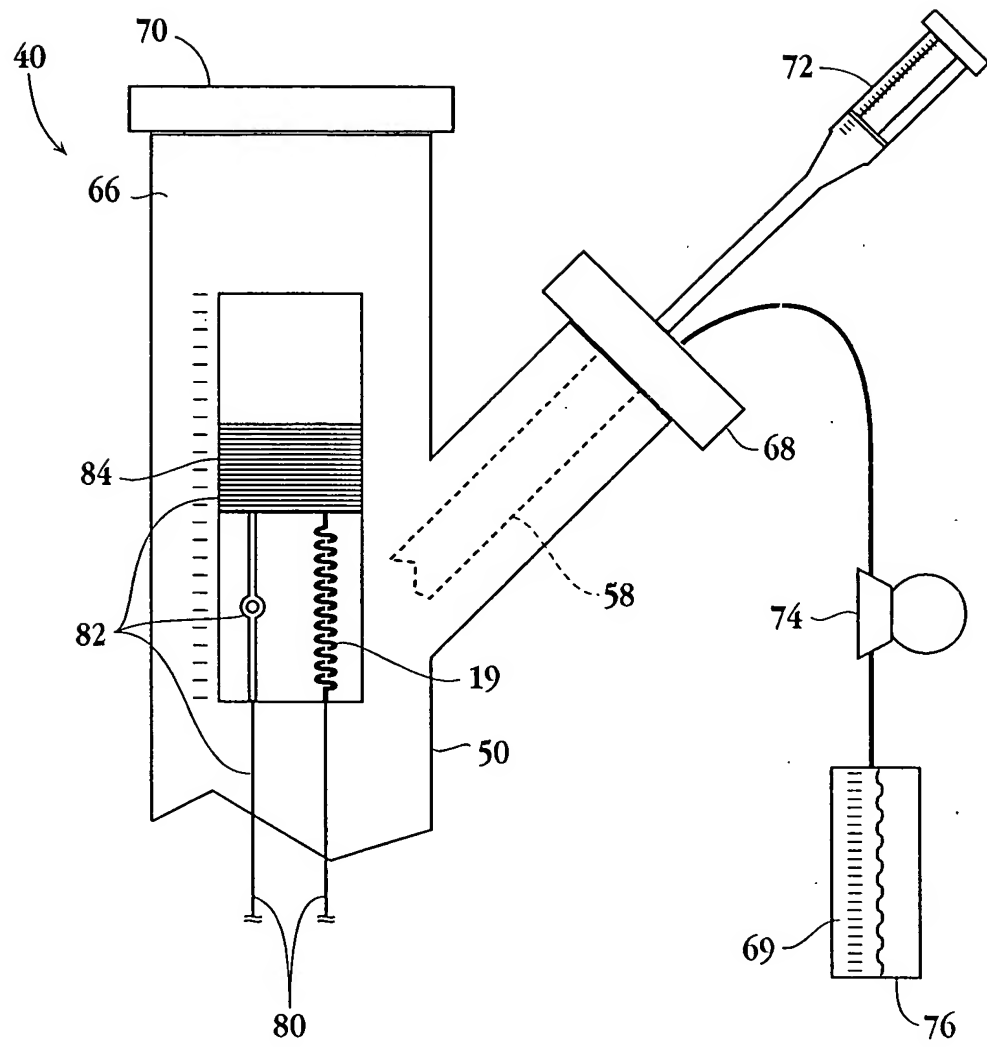

Fig. 2

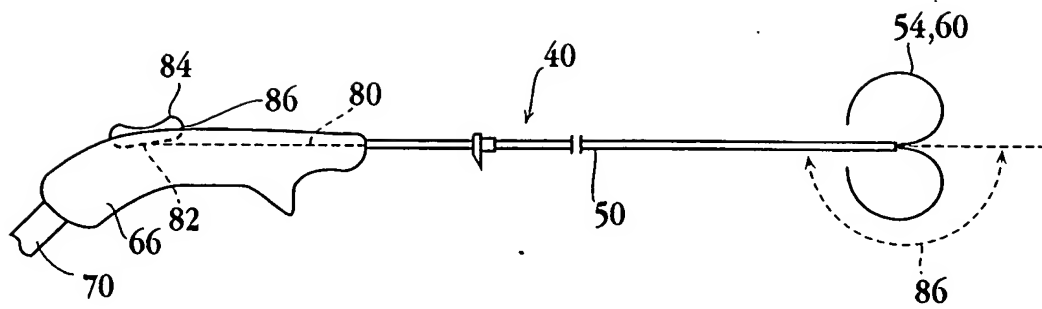

Fig. 3

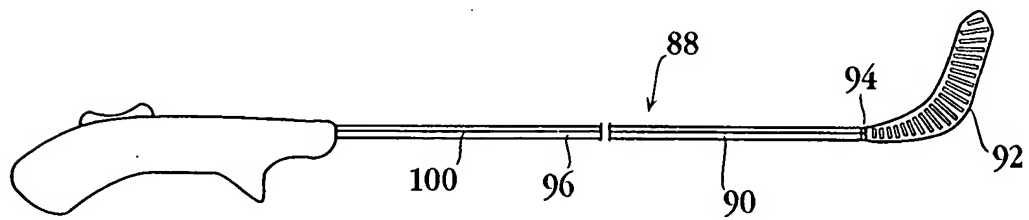

Fig. 4

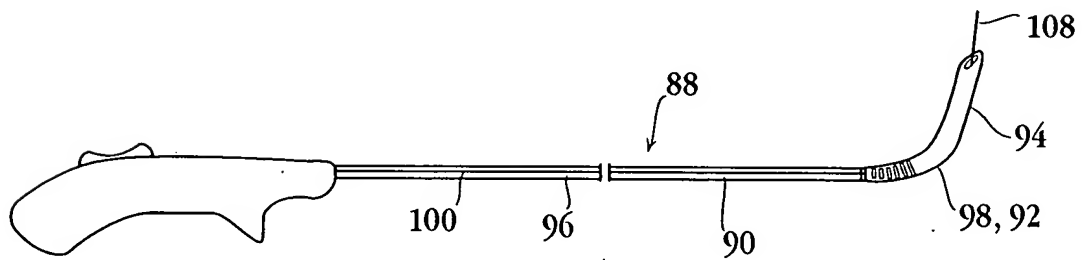

Fig. 5

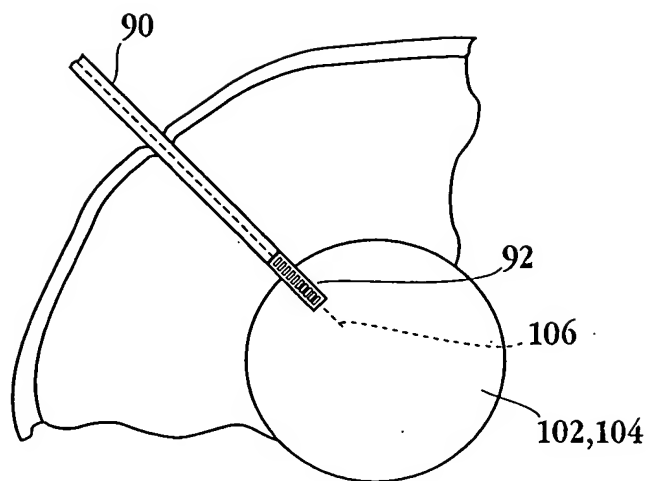

Fig. 6A

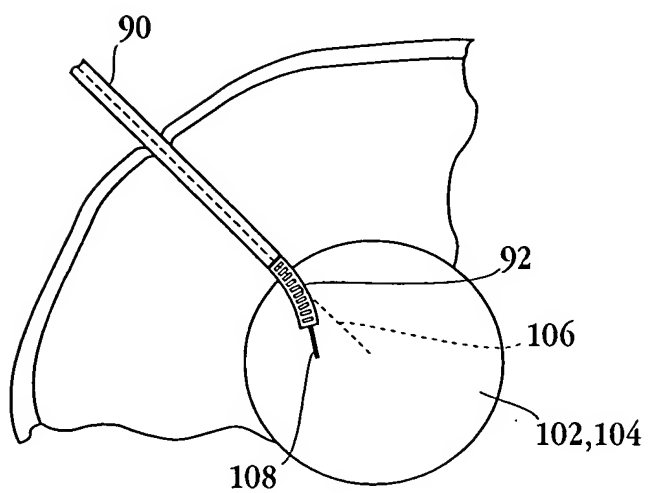

Fig. 6B

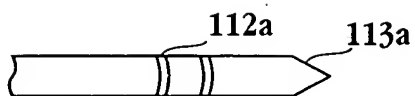

Fig. 7A

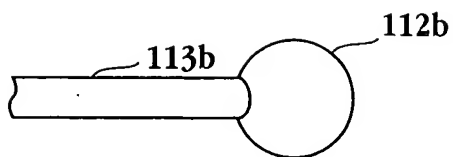

Fig. 7B

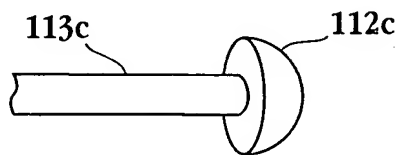

Fig. 7C

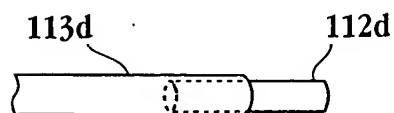

Fig. 7D

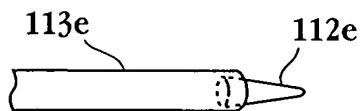

Fig. 7E

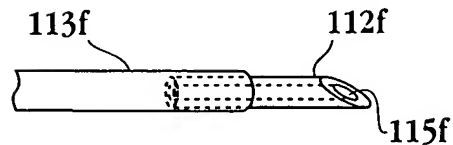

Fig. 7F

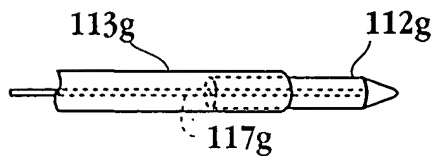

Fig. 7G

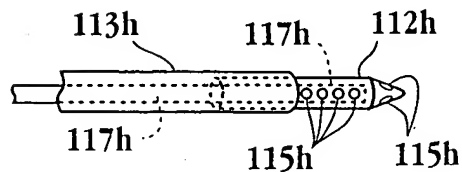

Fig. 7H

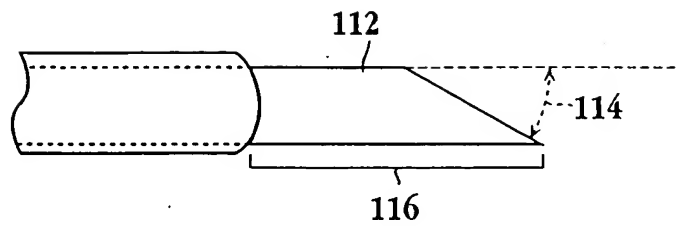

Fig. 8

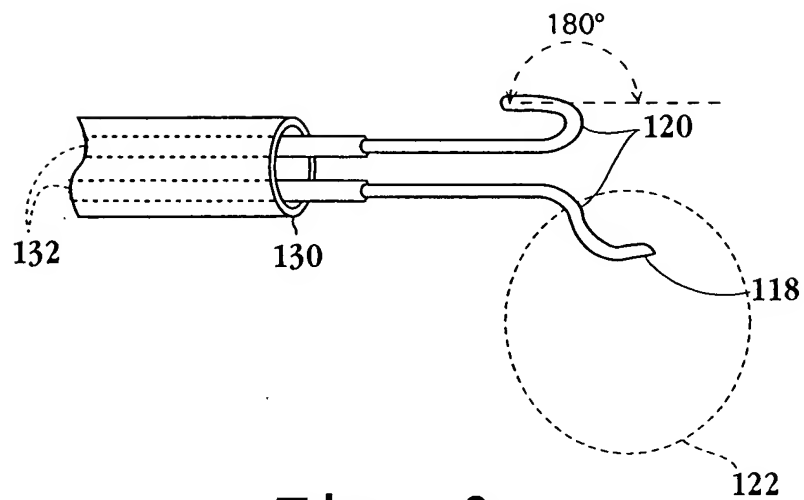

Fig. 9

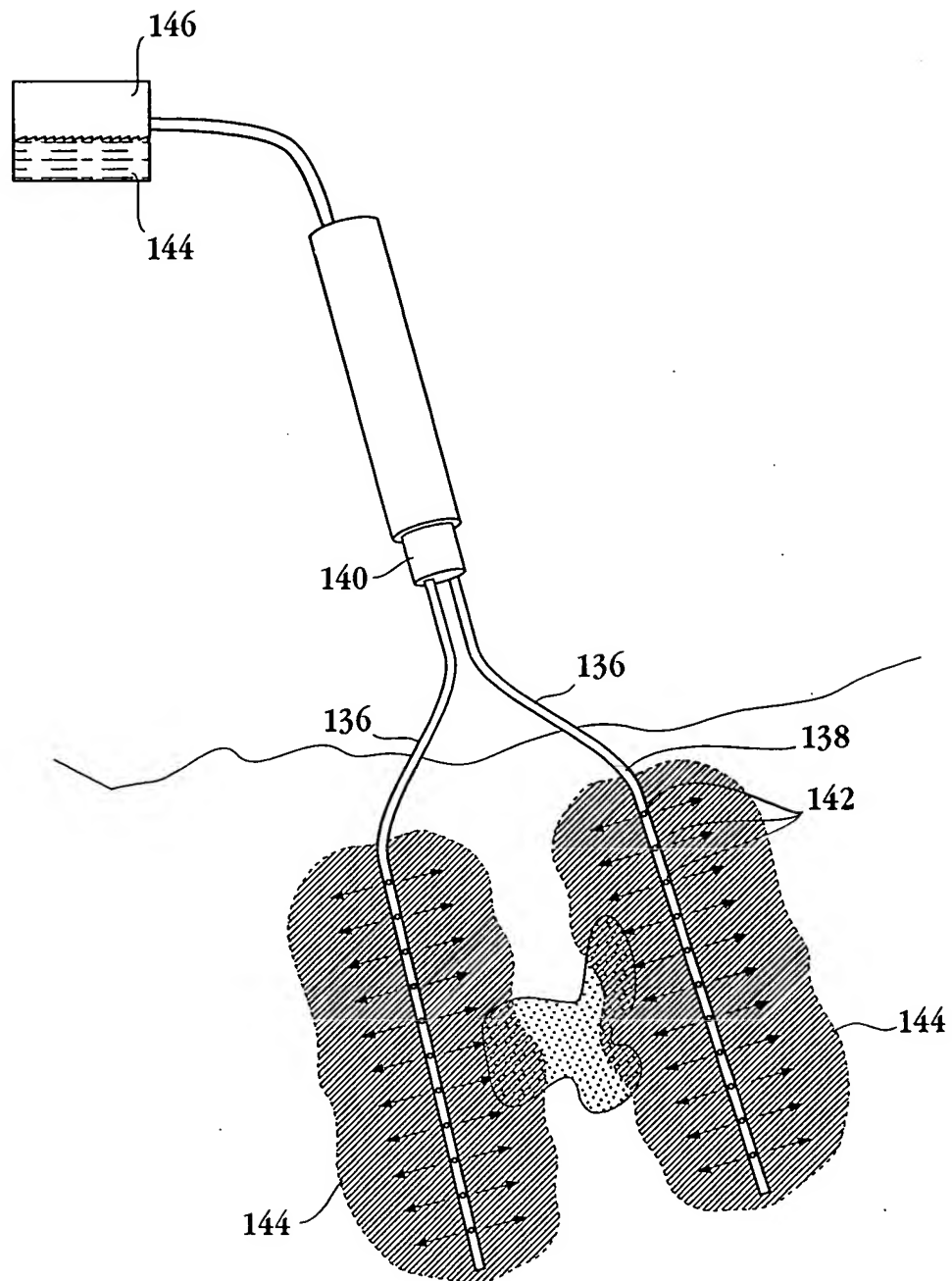

Fig. 10



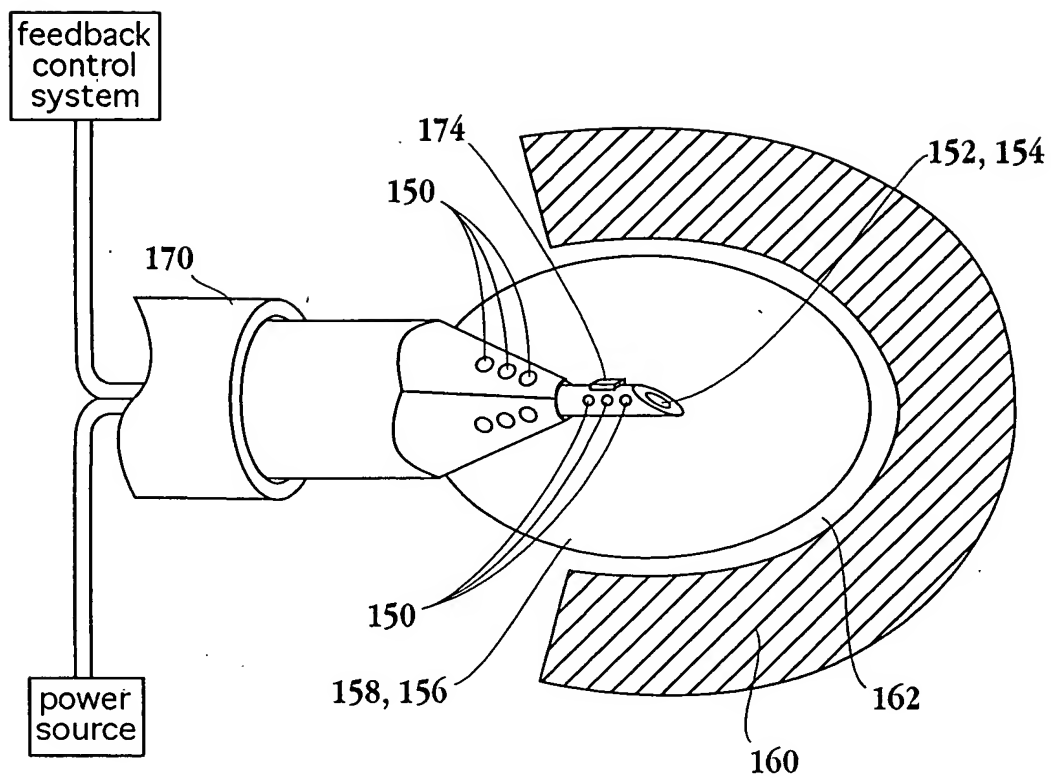

Fig. 11

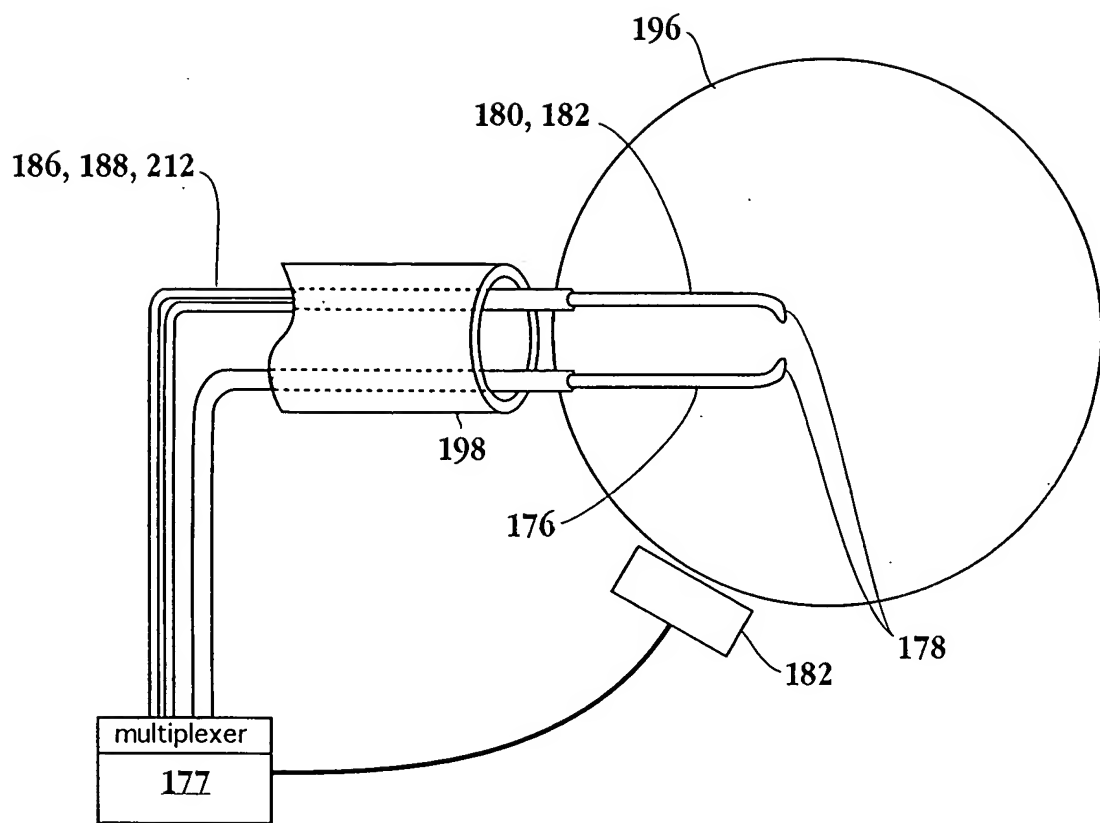

Fig. 12A

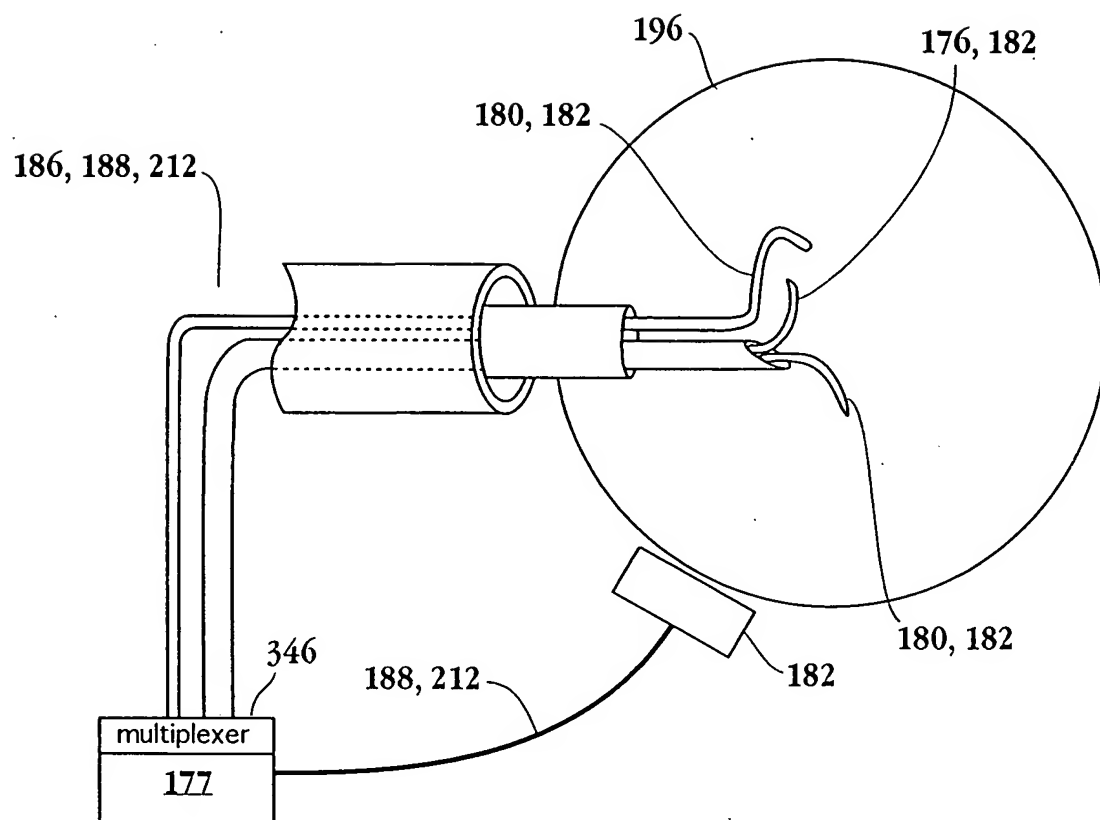

Fig. 12B



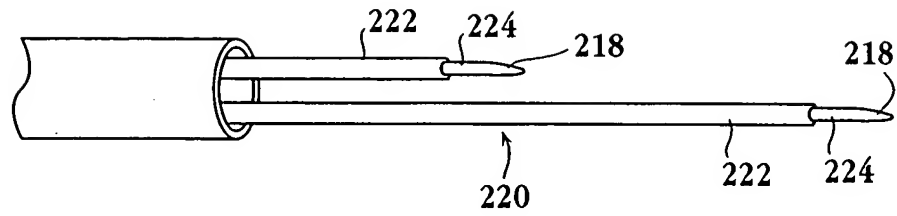

**Fig. 13A**



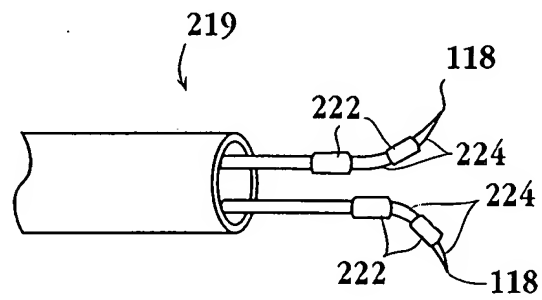

**Fig. 13B**



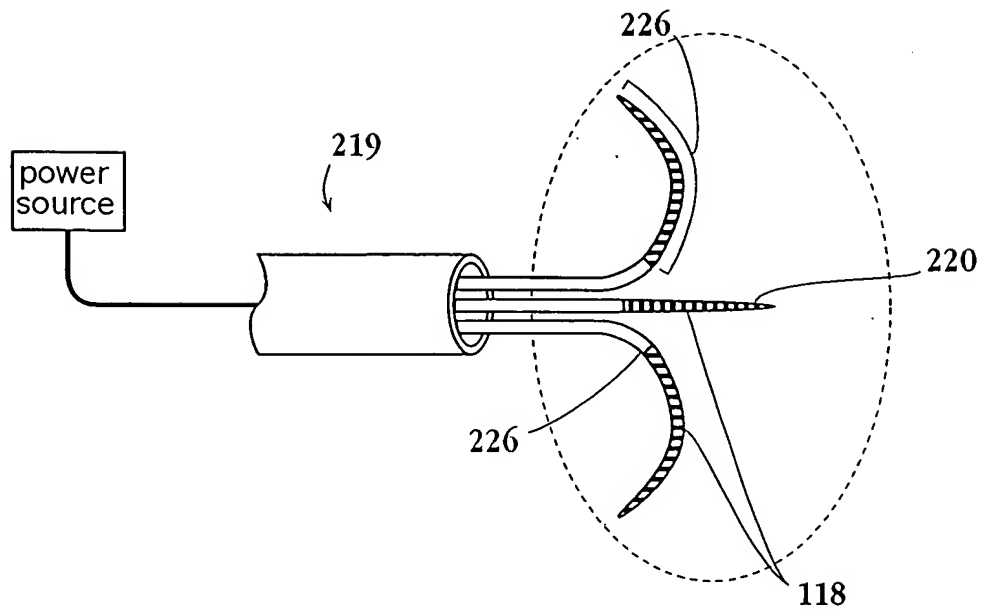

**Fig. 13C**

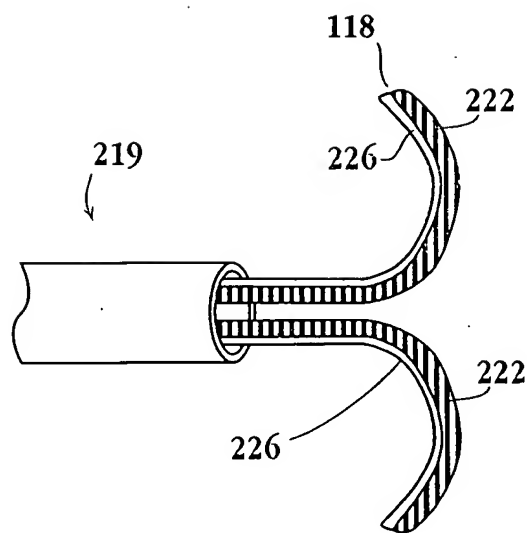

Fig. 14

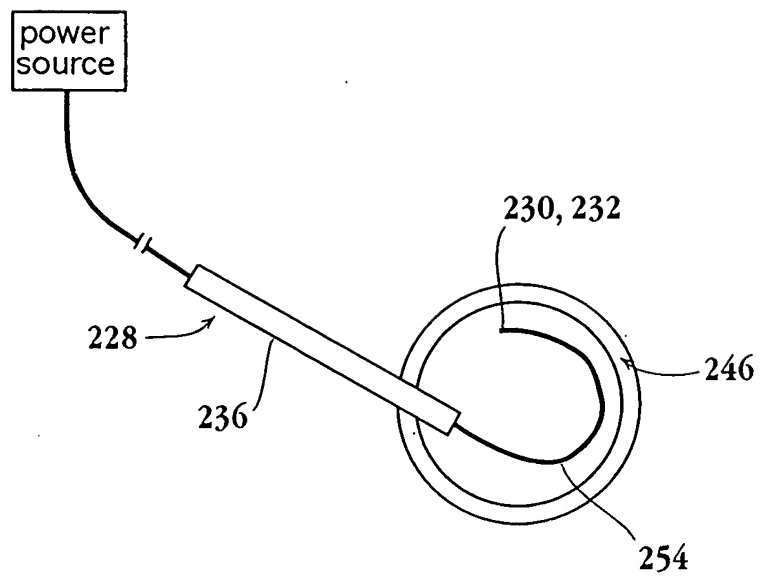

Fig. 15

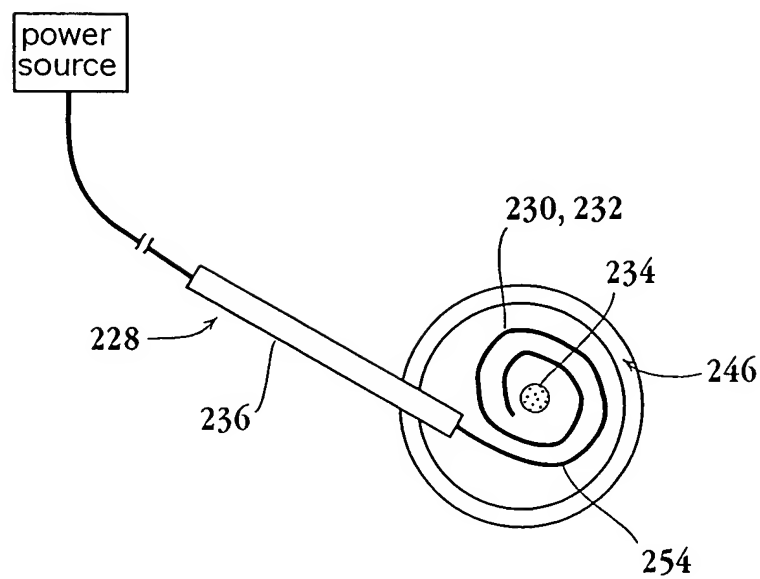

Fig. 16

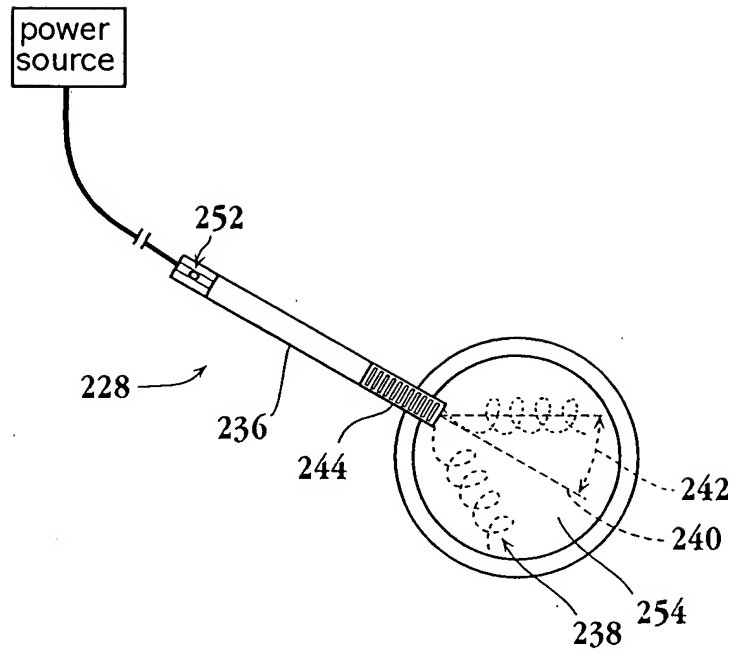

Fig. 17

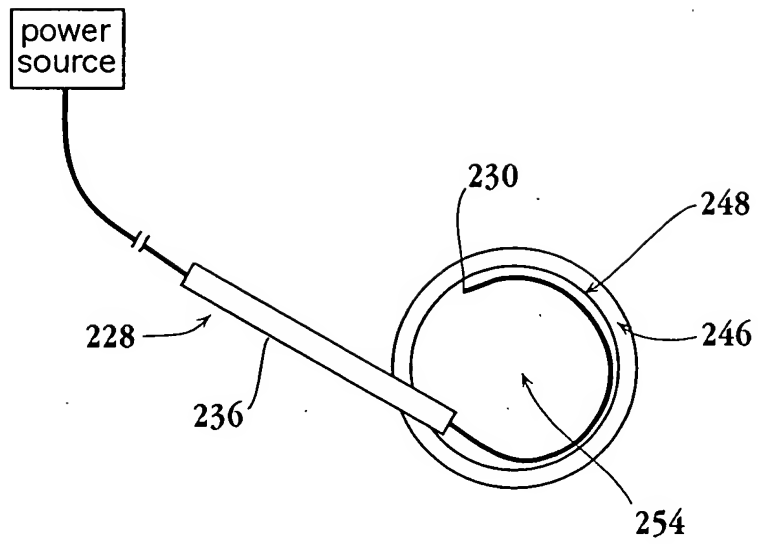

Fig. 18A

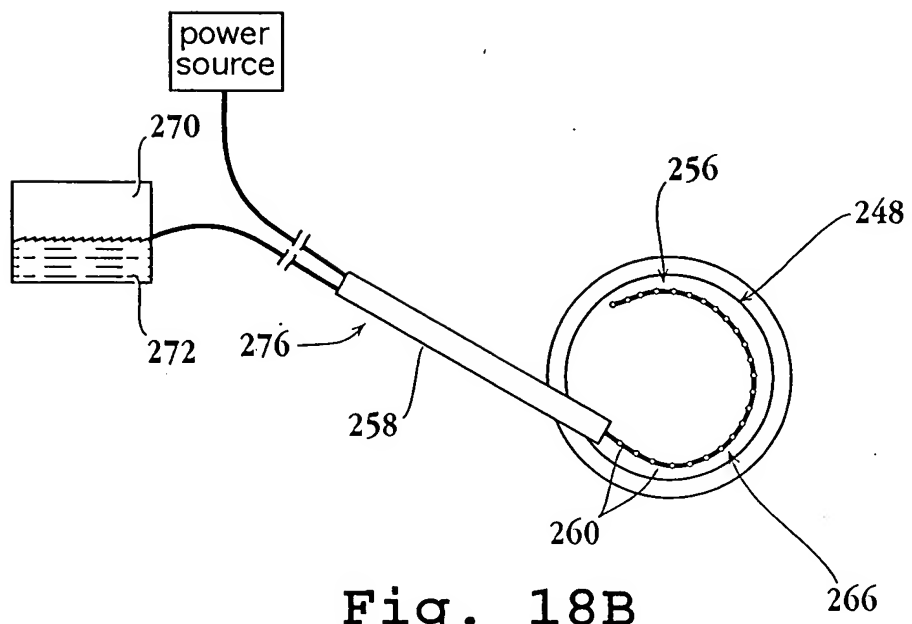

Fig. 18B



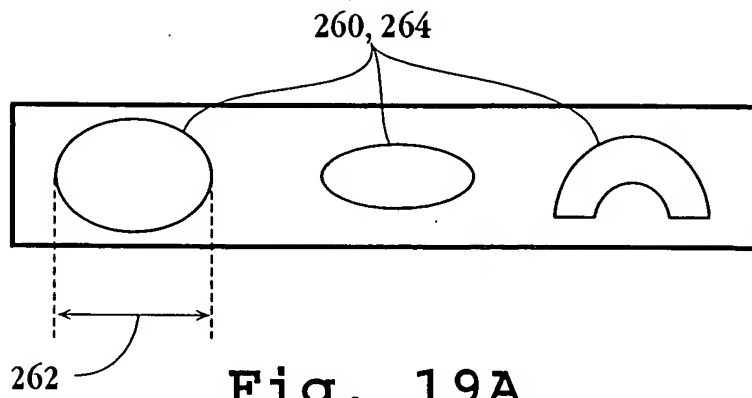

Fig. 19A

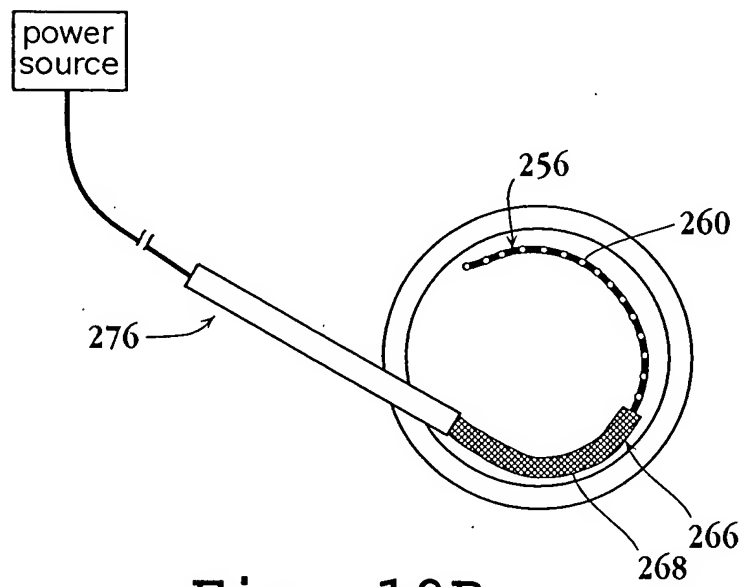

Fig. 19B

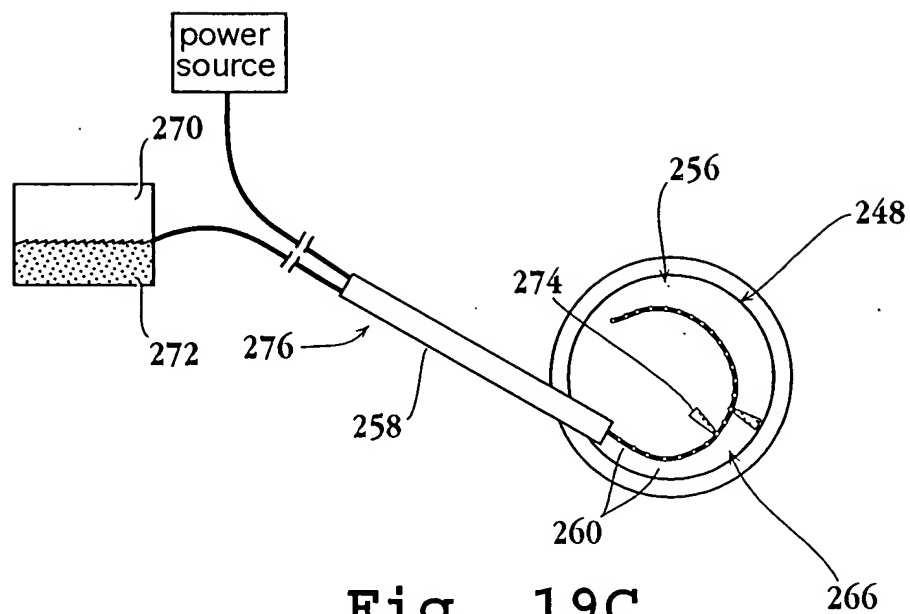

Fig. 19C

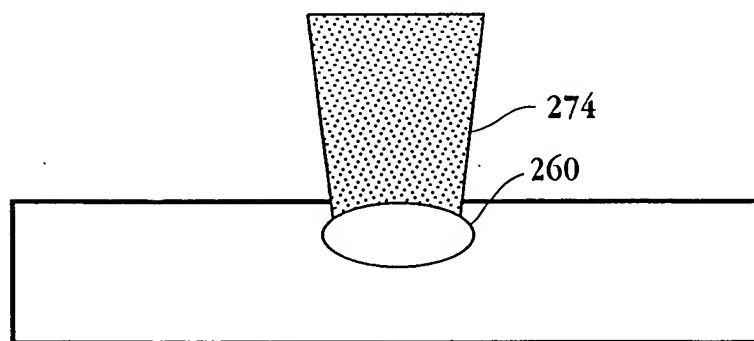

Fig. 19D

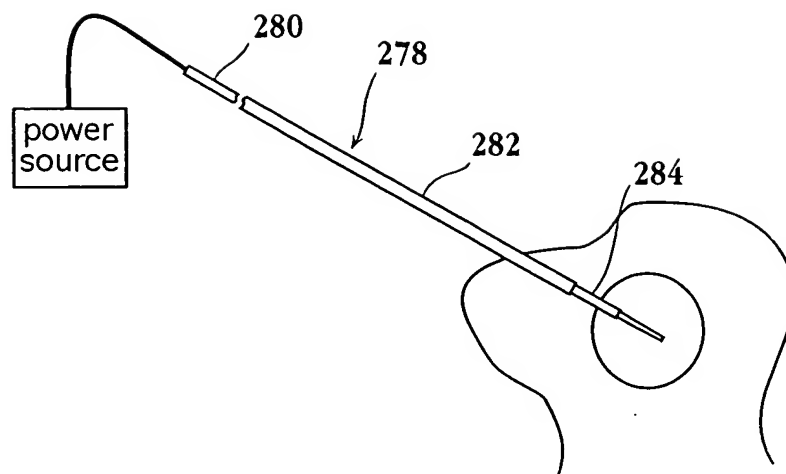

Fig. 20

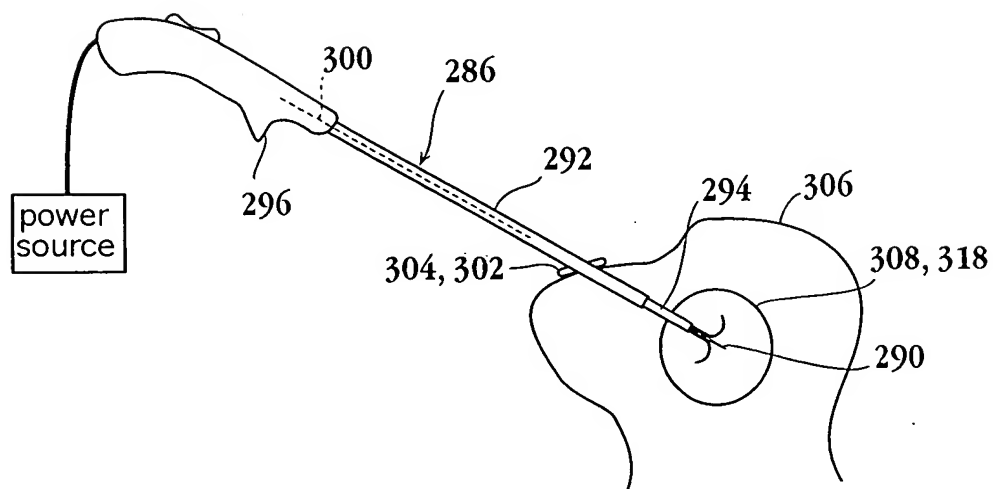

Fig. 21

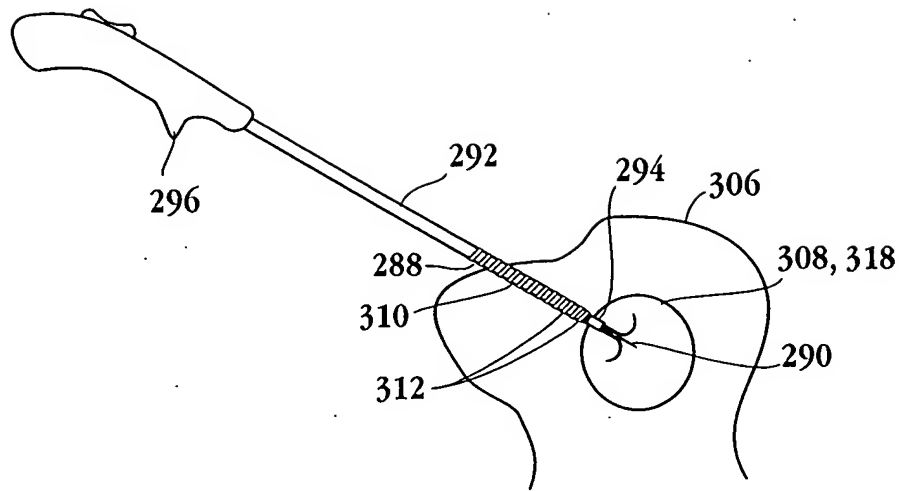

Fig. 22

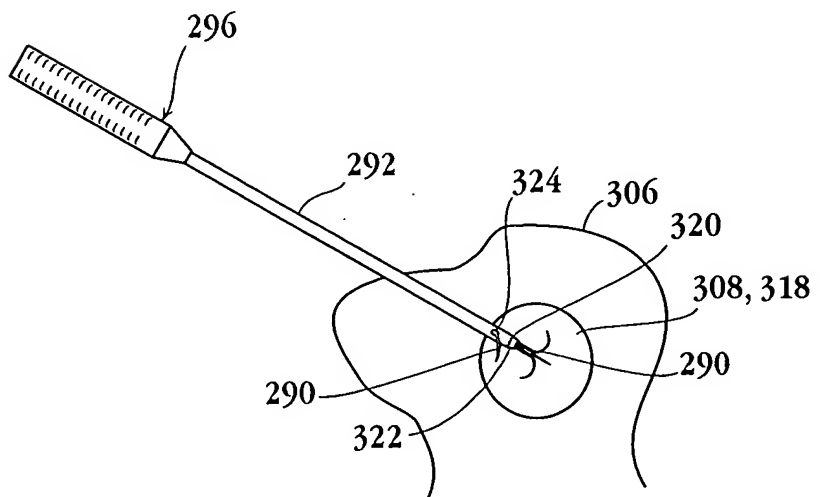

Fig. 23A

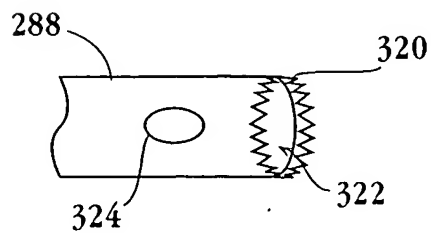

Fig. 23B

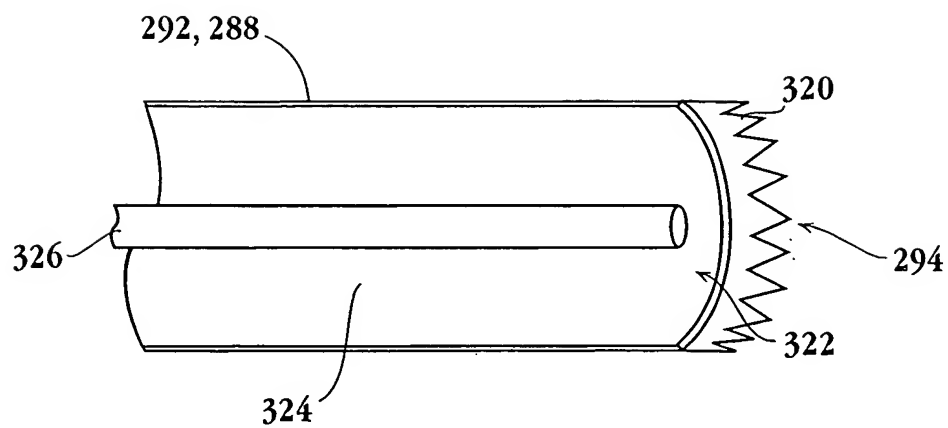

Fig. 24A

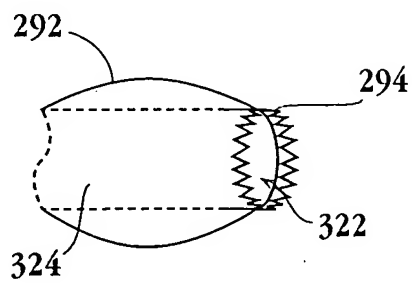

Fig. 24B

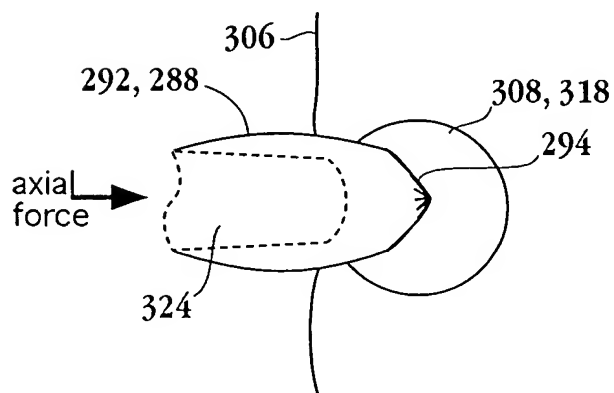

Fig. 24C



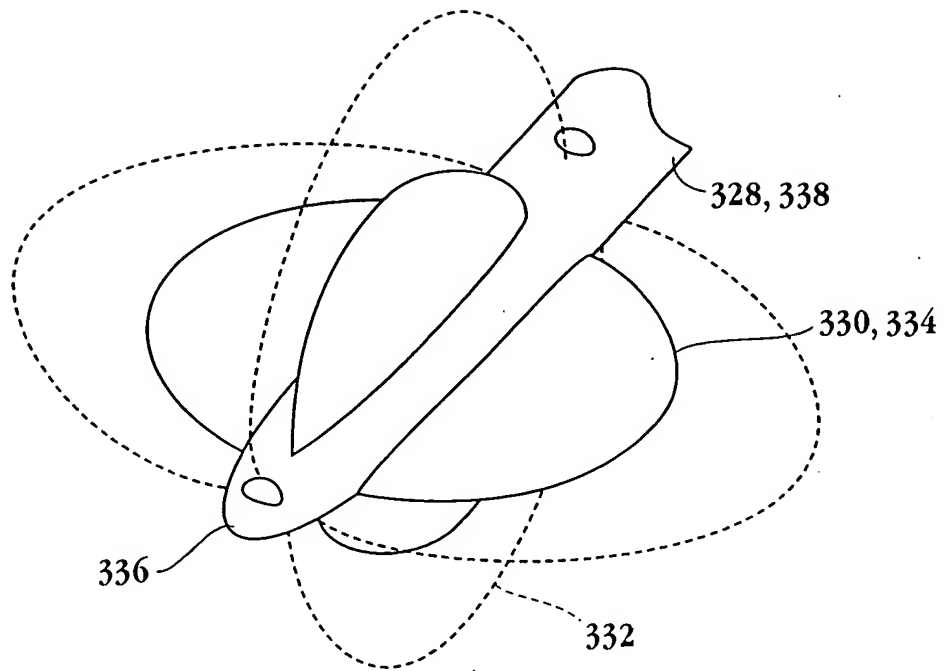

**Fig. 25A**



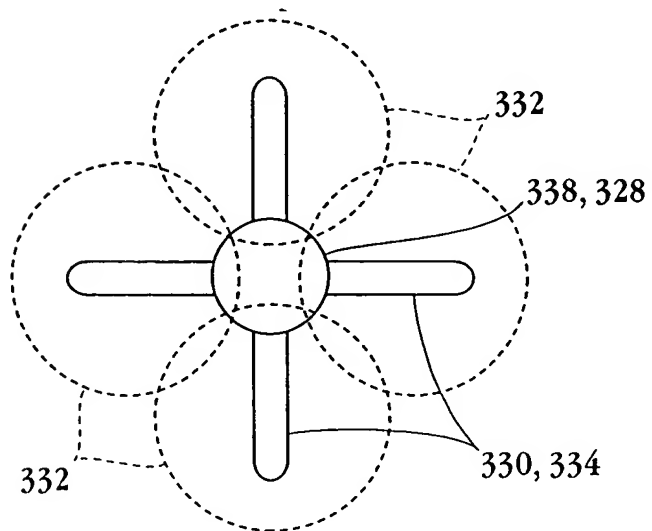

**Fig. 25B**



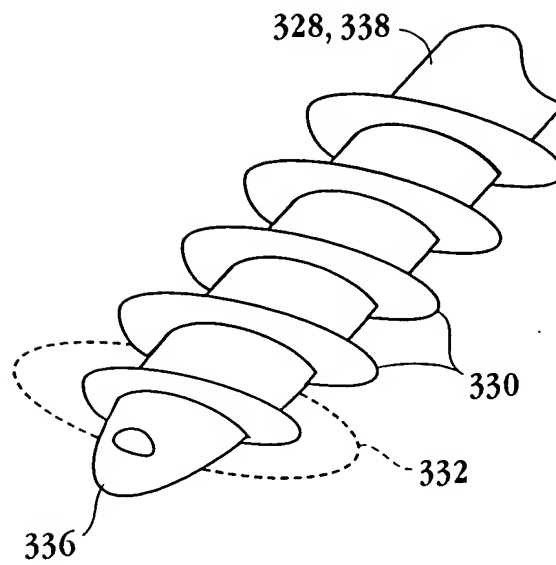

**Fig. 26**



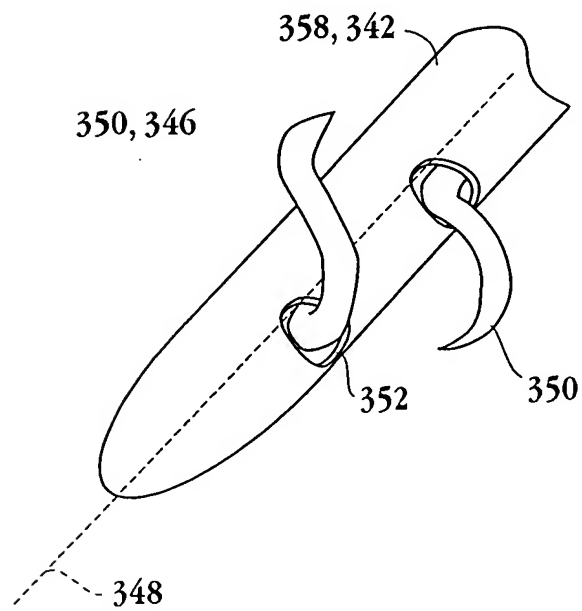

**Fig. 27**

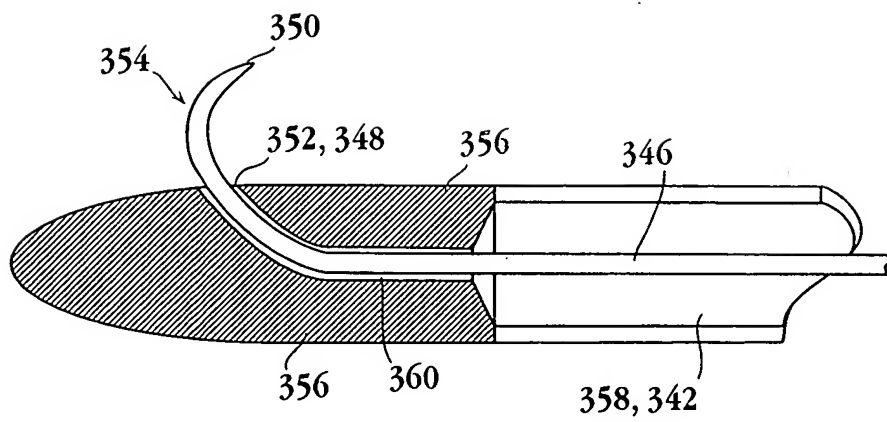

Fig. 28



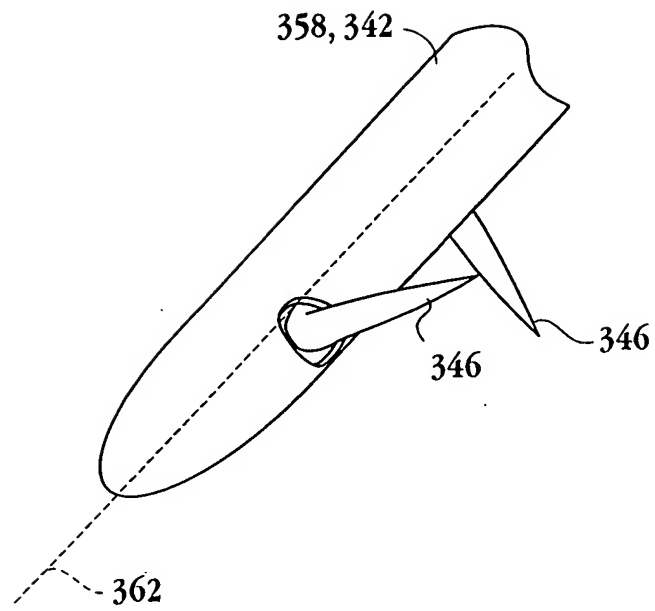

Fig. 29A

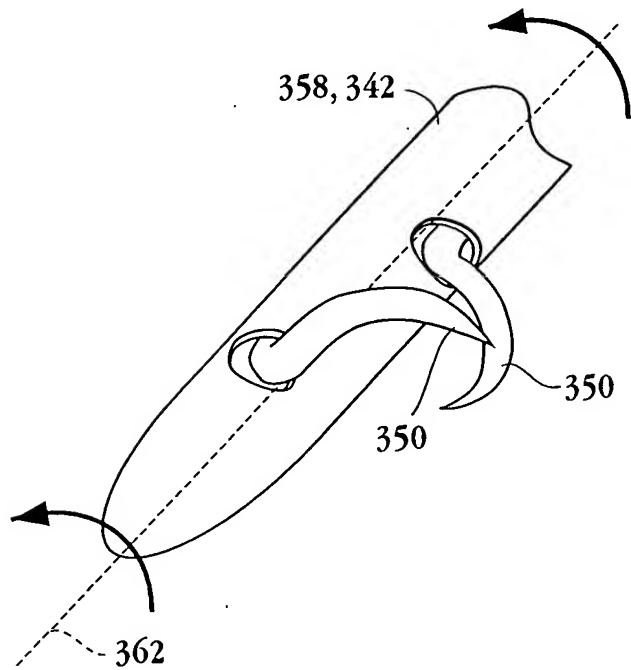

Fig. 29B

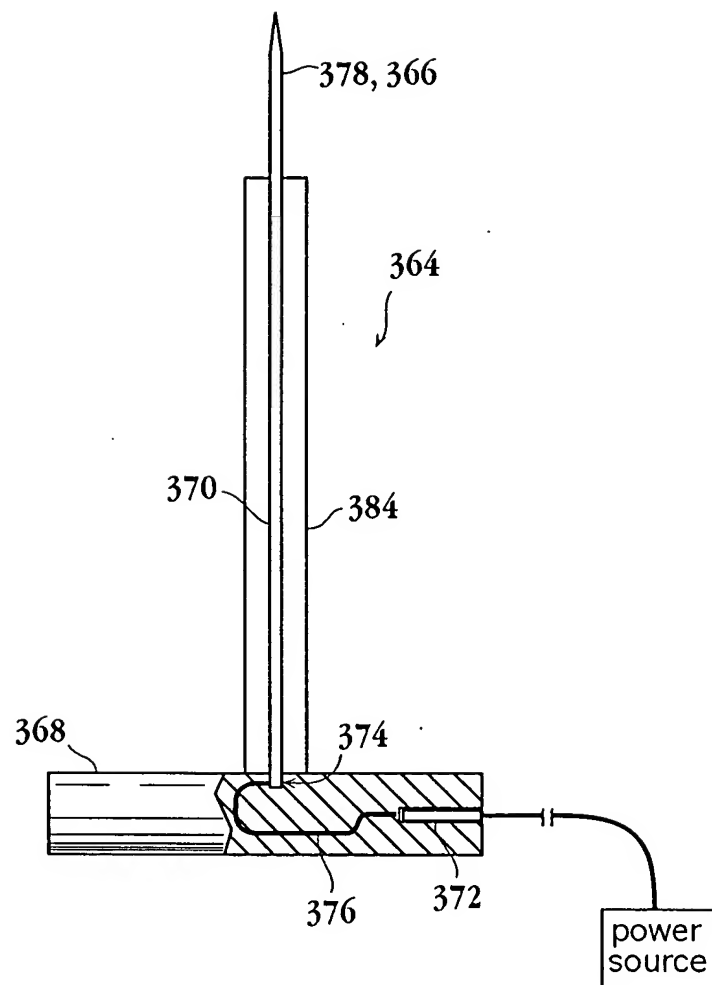

Fig. 30

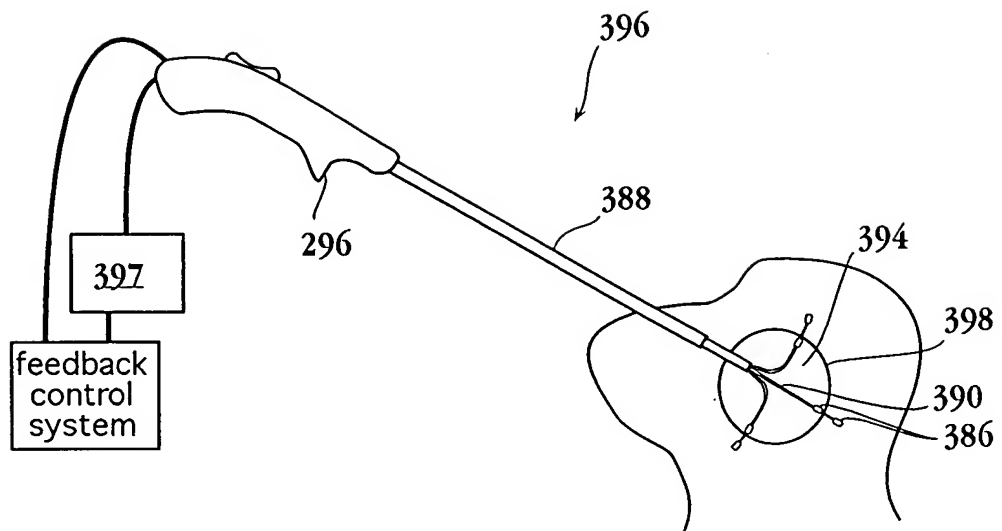

Fig. 31

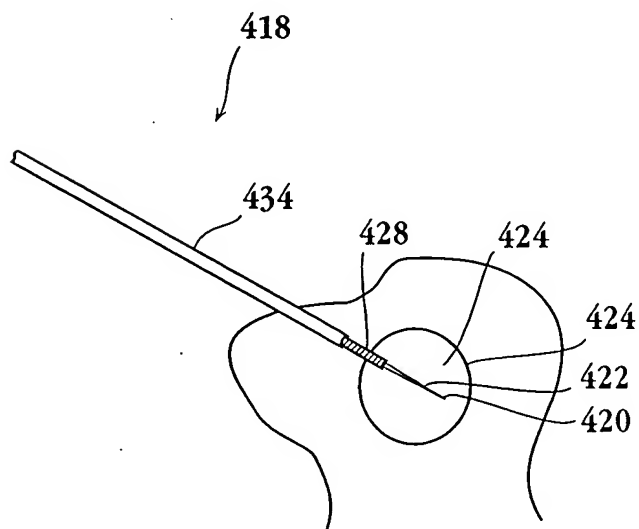

Fig. 33

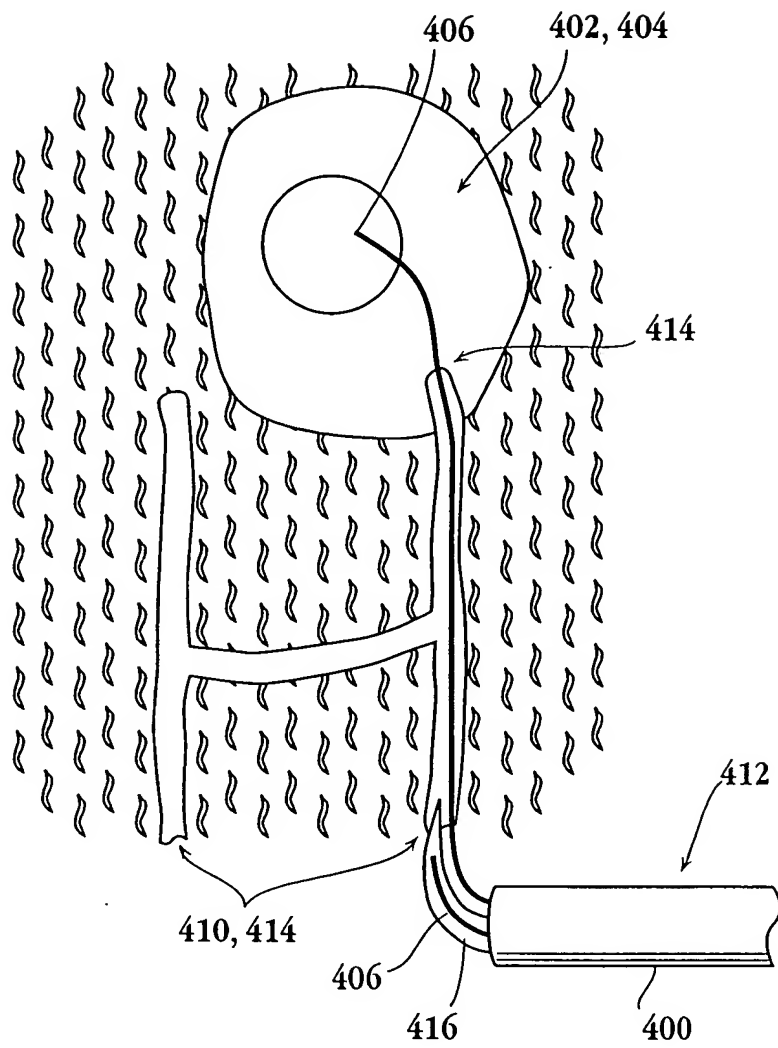

Fig. 32

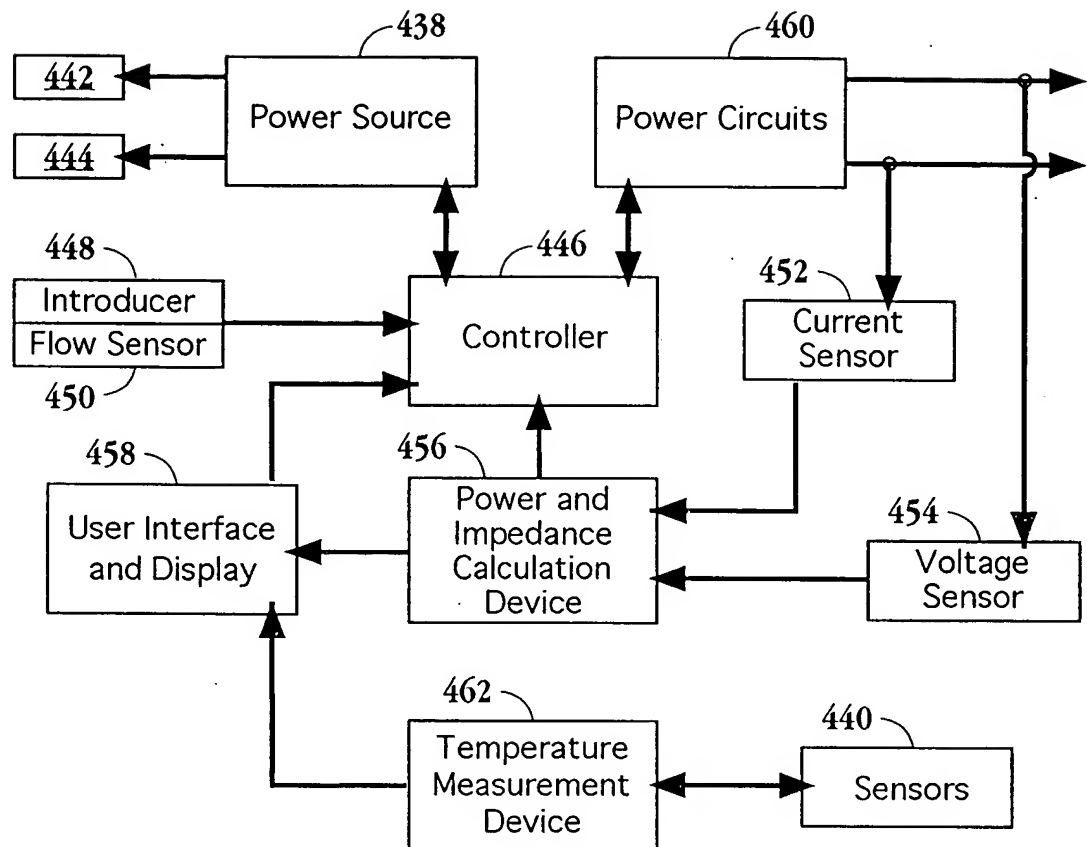

Fig. 34



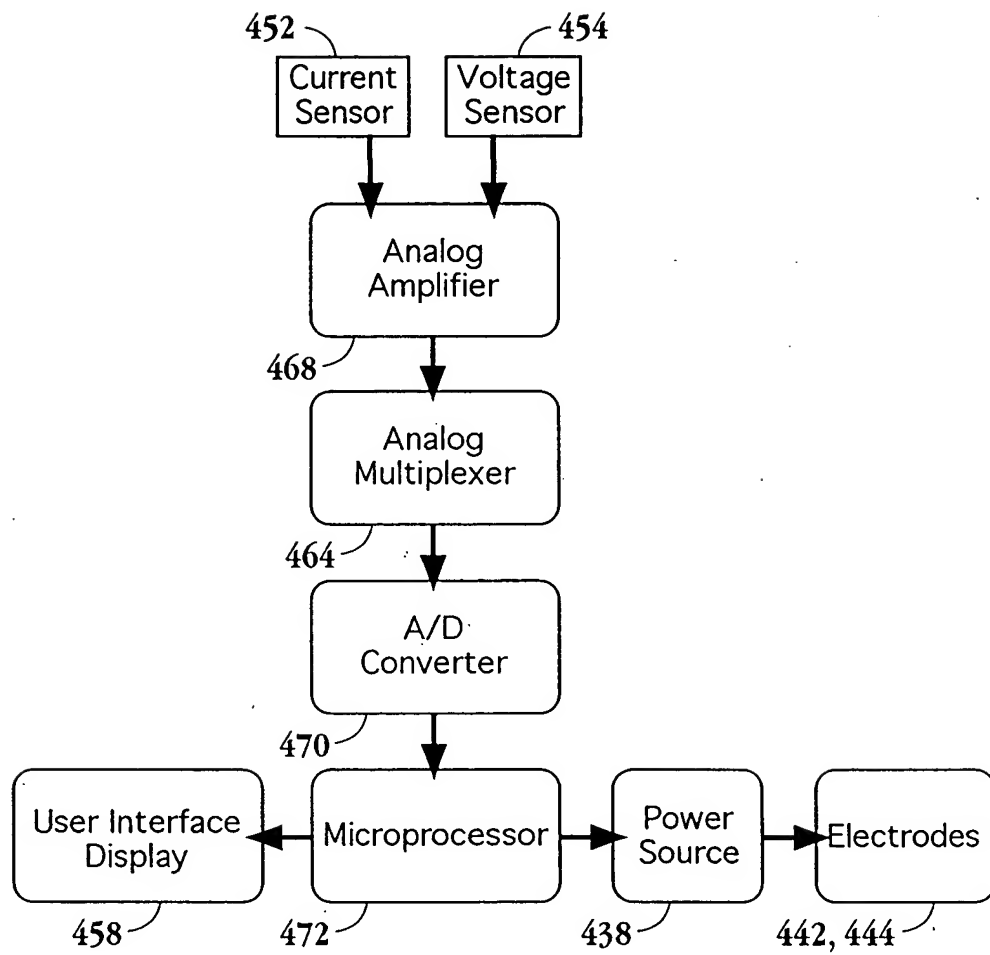

**Fig. 35**

Pt. No.	Age, M/F	Primary Neoplasm	Treatment Location	Lesion size CC_REXAP (cm)			Session No.	Deployment Diameter (cm)	Time at Target Temperature (min)	Total RF time (min)	Total Procedure Time (min)
1	57, F	Renal	Ilium	5.5	4.4	4.3	1	3,3,2,3,3	55555	56	150
2	54, M	Melanoma	Tibia	1.3	1.3	1.3	1	2,2,3,3	10101010	50	195
3	65, M	Lung	Rib, Body wall and Liver	6.3	4.3	8.3	1	4,3,3,3,5,3	15,10,10,10,25,10	95	187
4	68, M	Colorectal	Sacrum	10.0	10.5	7.0	1	4,4,4,4,4,4,4,4,4,4,4,4	10,8,5,5,5,5,5,5,5,5,5,5,5	60 63 120	
5	68, F	Colorectal	Rib	2.3	1.0	1.8	2	1,1	5,5	16	120
6	67, F	Endometrial	Pubic symphysis	3.5	3.9	2.9	1	3,3,3,5	7,7,10,20	54	130
7	66, M	Bladder	Ilium	3.5	6.4	6.3	1	3,3,4,2,4,5	10,30,10,4,15,30	31	130
8	65, M	Renal	Ilium	5.0	3.0	4.0	1	3,3,3,3	5,5,5,5	30	130
9	78, F	Colorectal	Vertebral, Body and Rib	5.0	8.0	3.0	1	2,2,3	5,5,7	23	90
10	68, F	Colorectal	Sacrum	10.0	7.5	9.1	1	2,3,4,4,3	5,5,5,5,5	36	133
11	66, M	Renal	Ilium	3.1	2.6	3.5	1	3,5,5,5	3,8,8,8,8	41	105
12	56, M	Renal	Talus				1	3,3	8,8	32	75

Fig. 36